

II Congrés d'Ecografia Clínica en Atenció Primària (EcoAP)

"Enlaira't amb l'Ecografia"

TALLER ECOGRAFIA CUTÀNIA

M Mar Ballester · Rosa Senan · Lorena Díez

Clara Vilavella · Montse Andreu · Isa González

Membres GdT Dermatologia i ECOAP

2 i 3 de juliol de 2026
Campus Universitari Igualada - UdL
Ciències de la Salut
Igualada

Limitacions i errors habituals...RECORDEU!!!

OBJECTIUS



1. IDENTIFICAR CAPES DE LA PELL I ANNEXES
2. ECOGRAFIAR LES UNGLES
3. LESIONS BENIGNES: Q. Seborreiques, lipomes, hematomes, dermatofibromes o cossos estranys...

Com treballar en el “primer centímetre de pell”

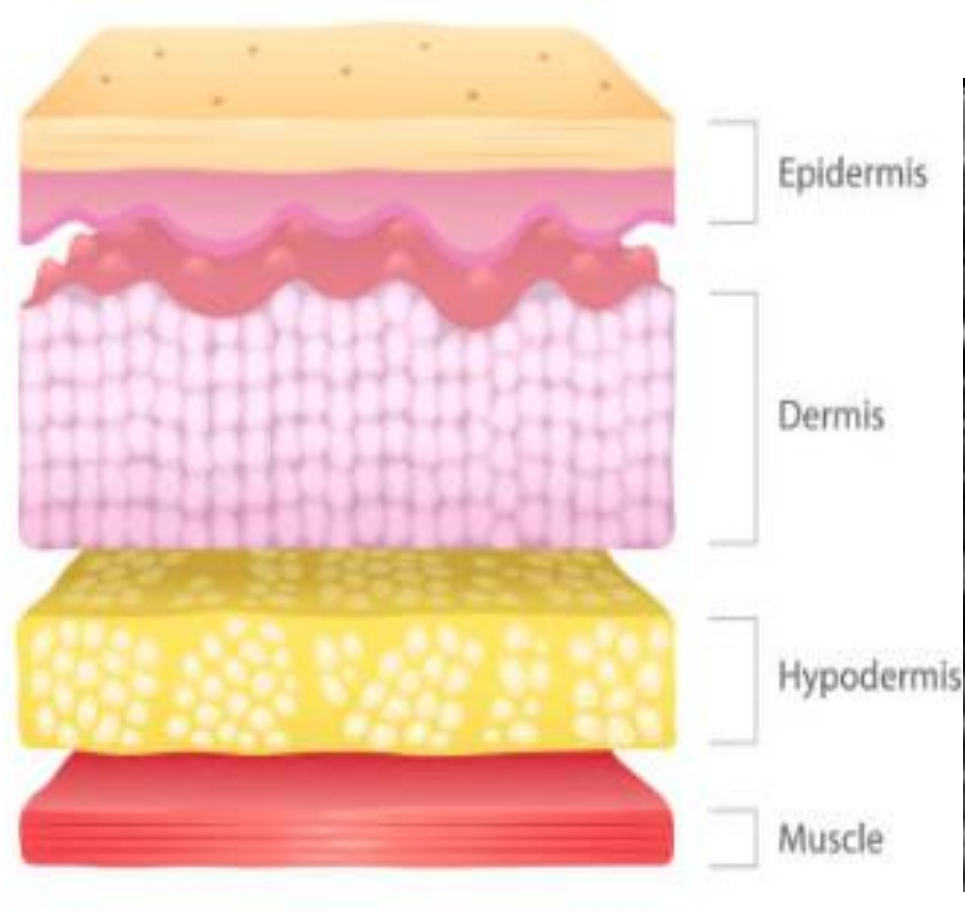

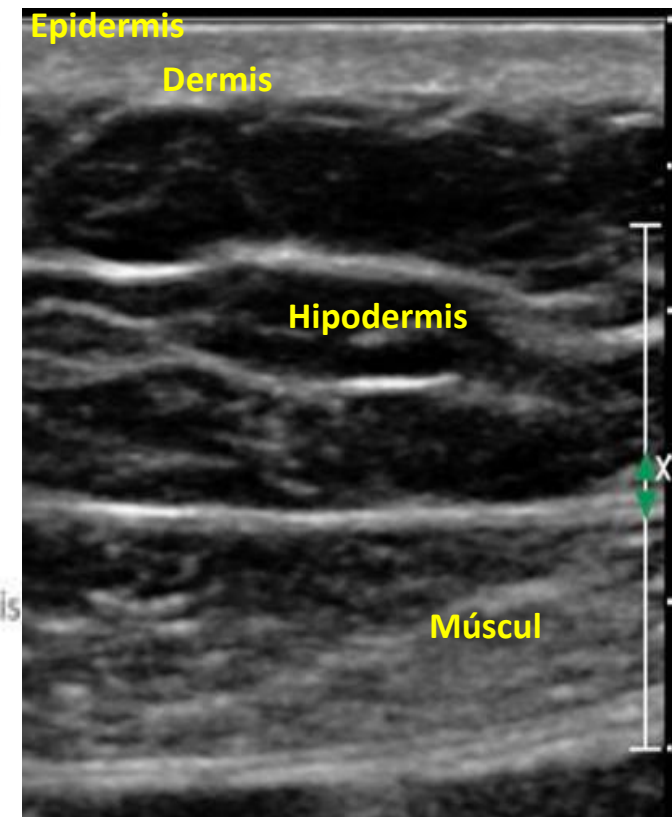

UNGLES PER ECOGRAFIA

- Plec proximal- Matriu
- Taula Unguial: bilaminar o +
- Llit unguial
- Falange distal o articulació
- Tendó



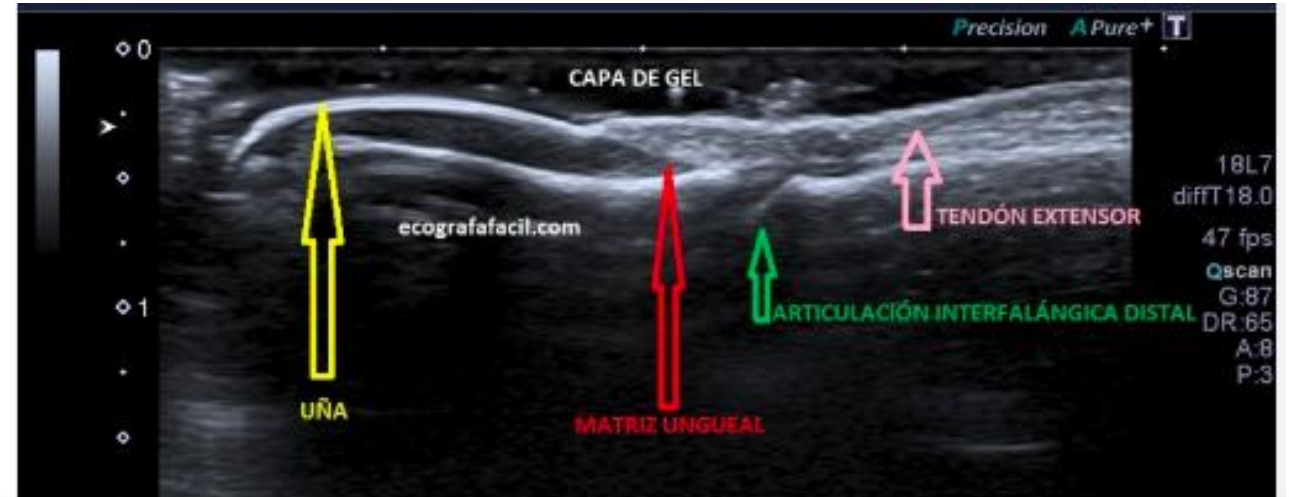

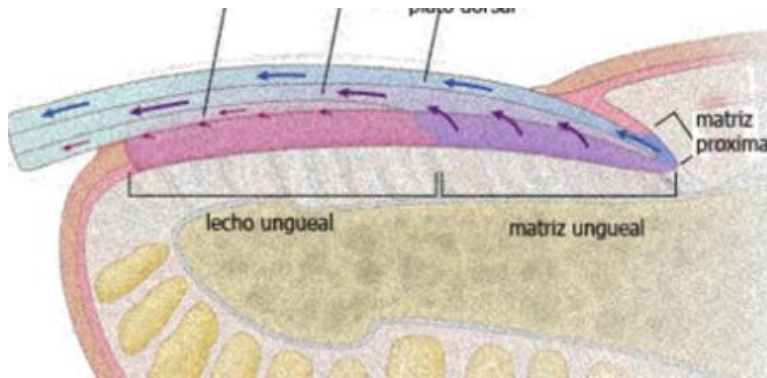

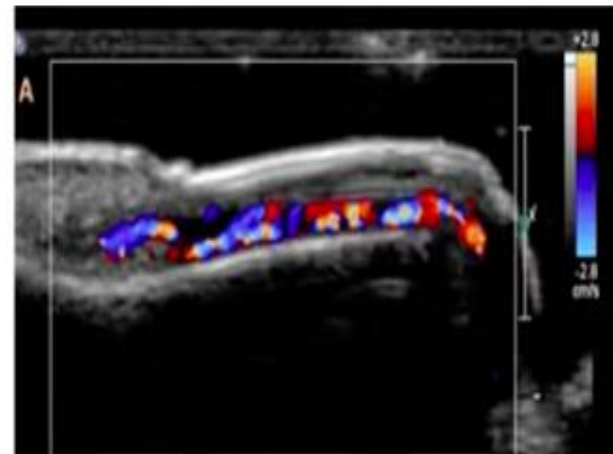

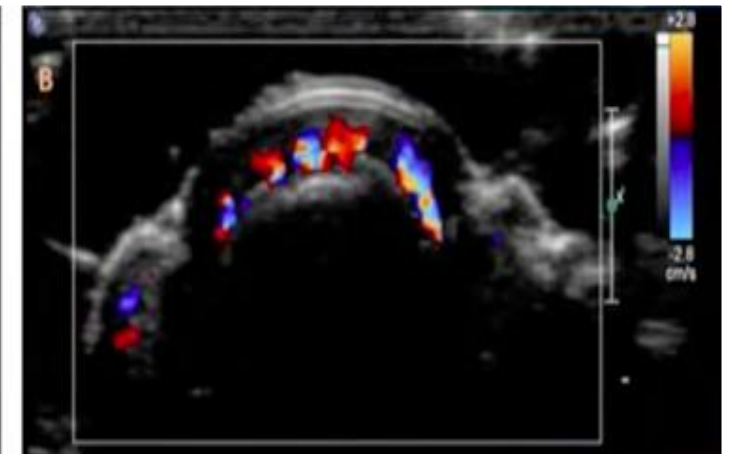

QUERATOSIS SEBORREICA



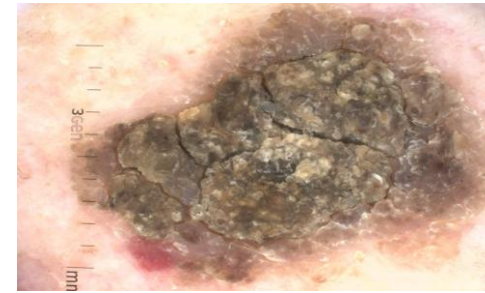

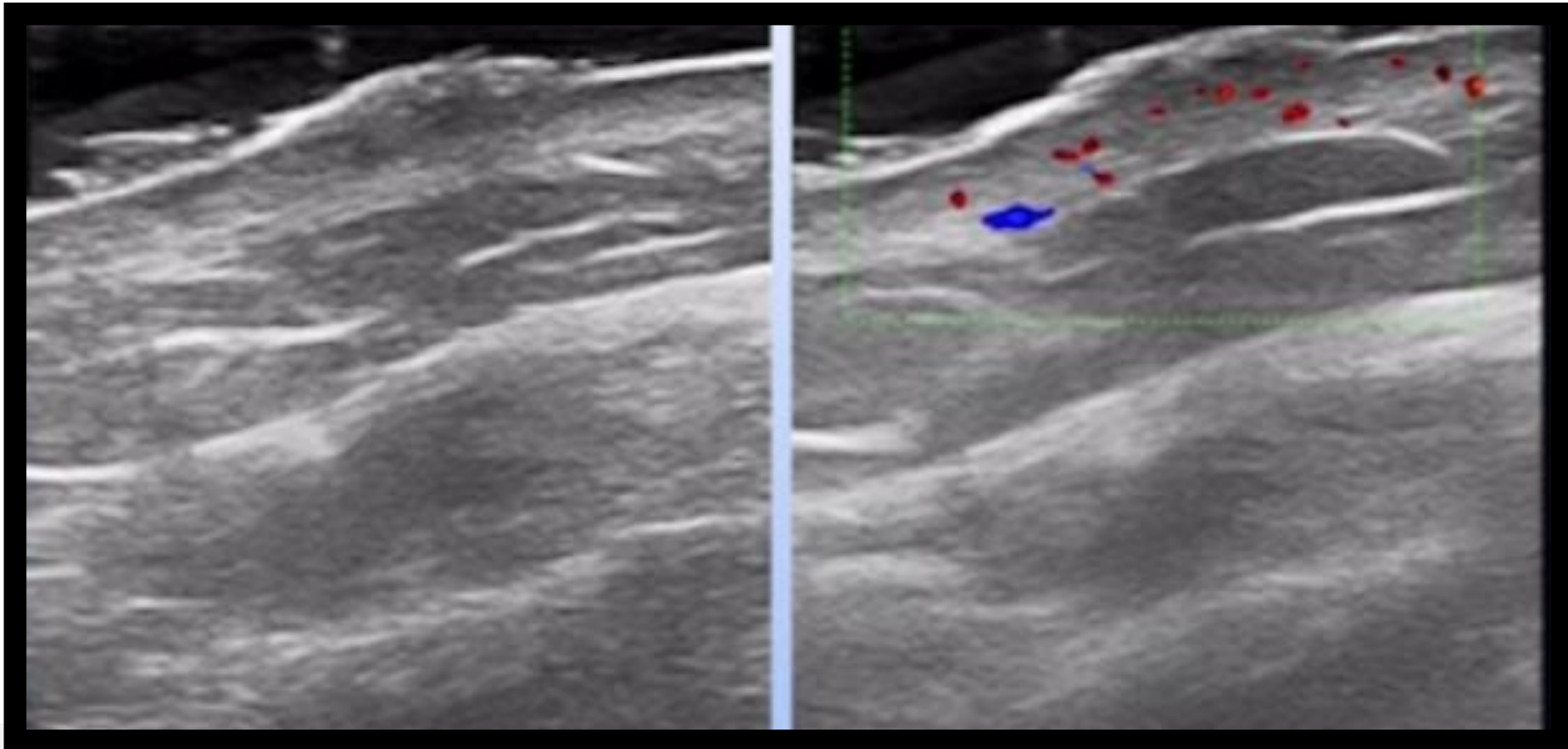

DERMATOFIBROMA



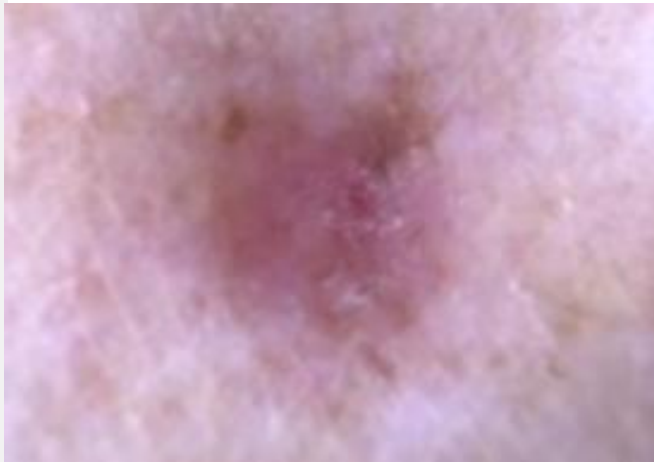

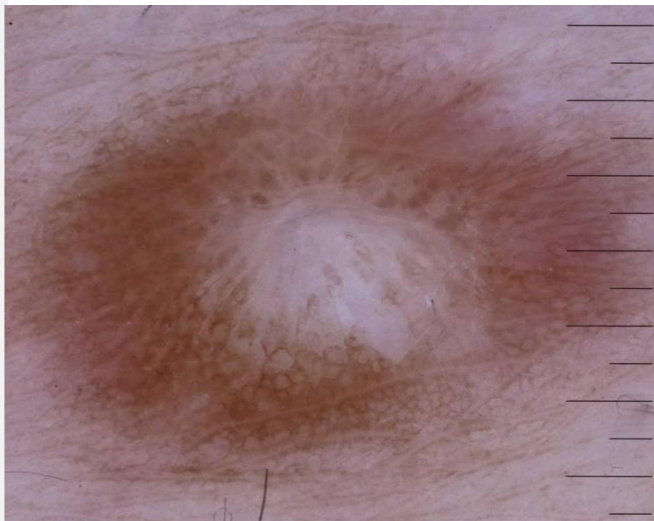

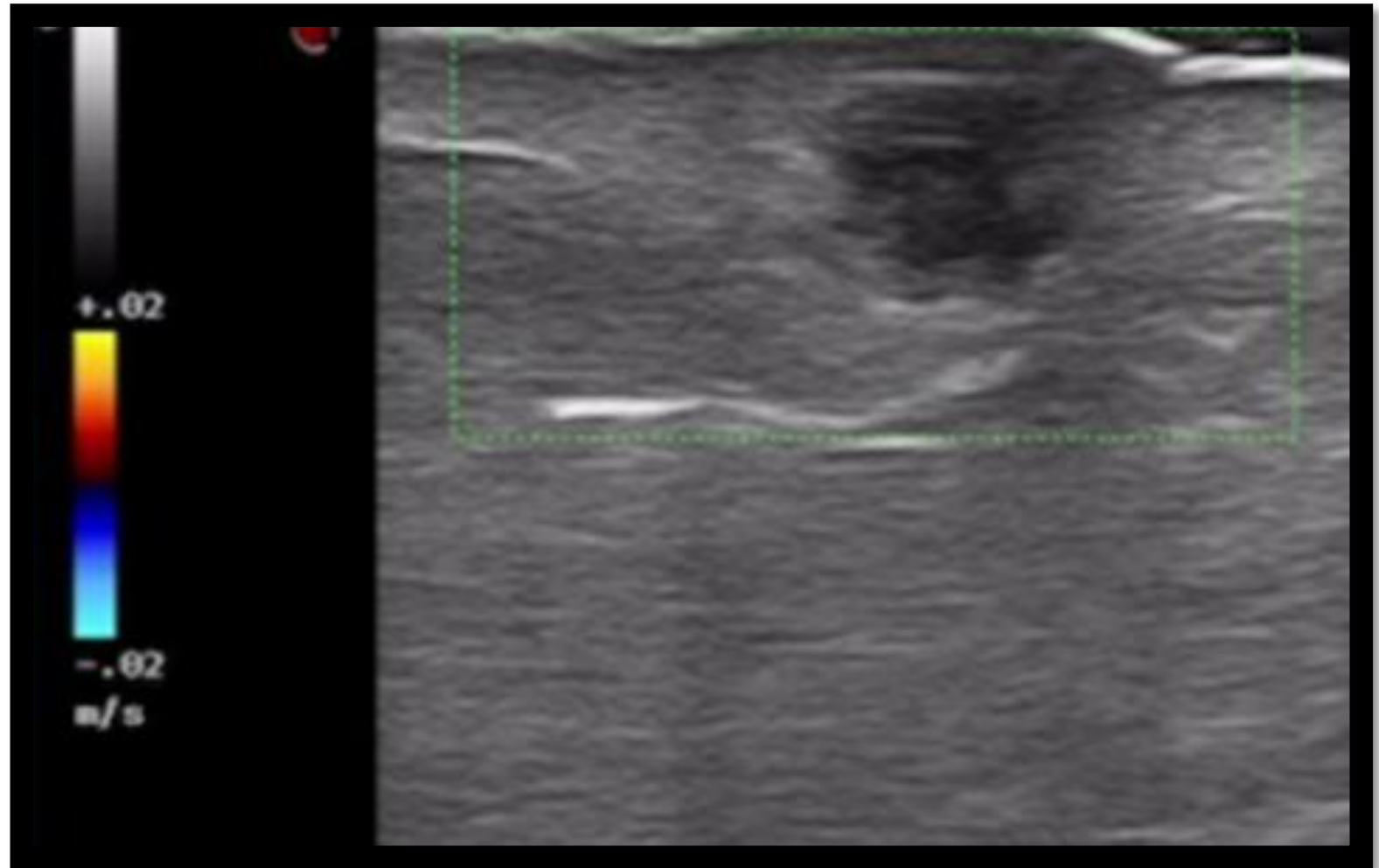

COSSOS EXTRANYS



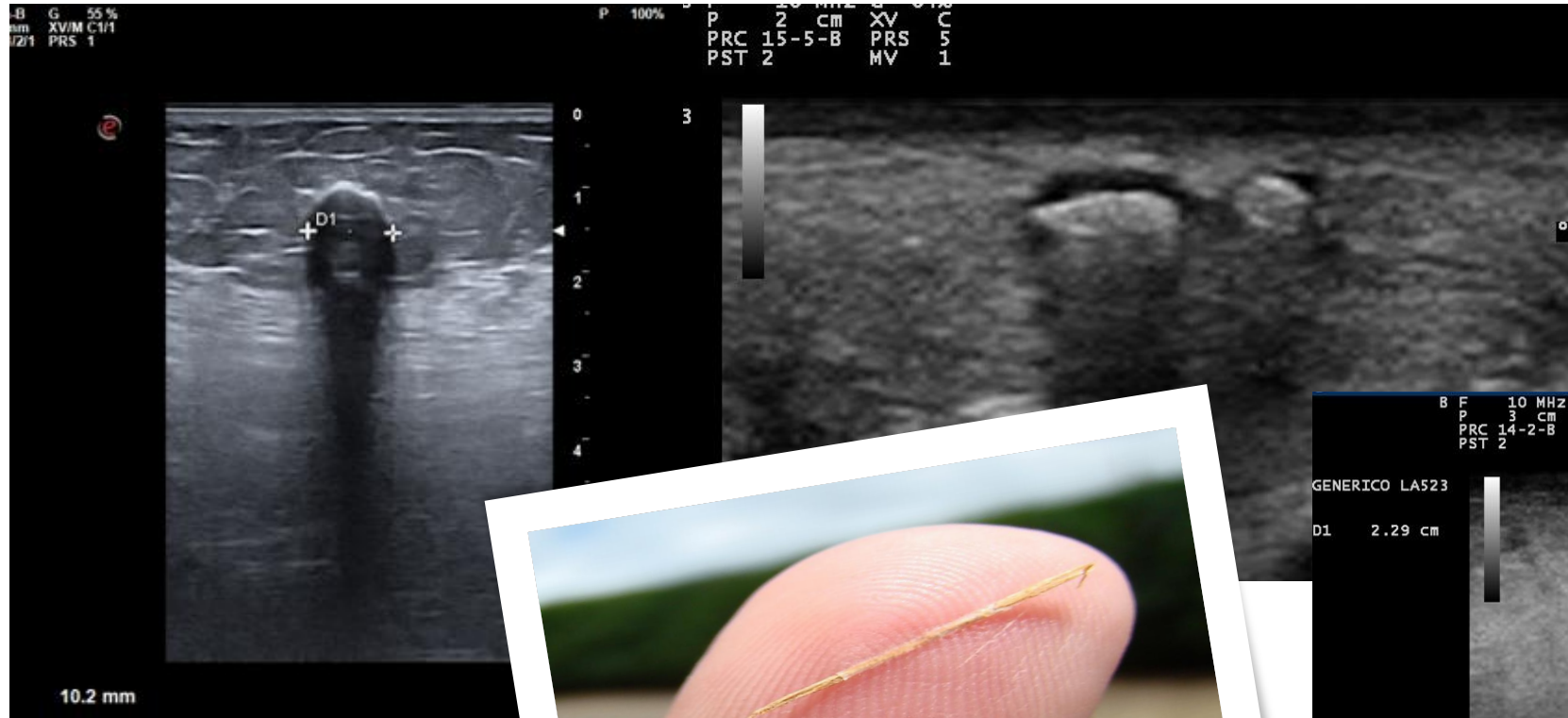

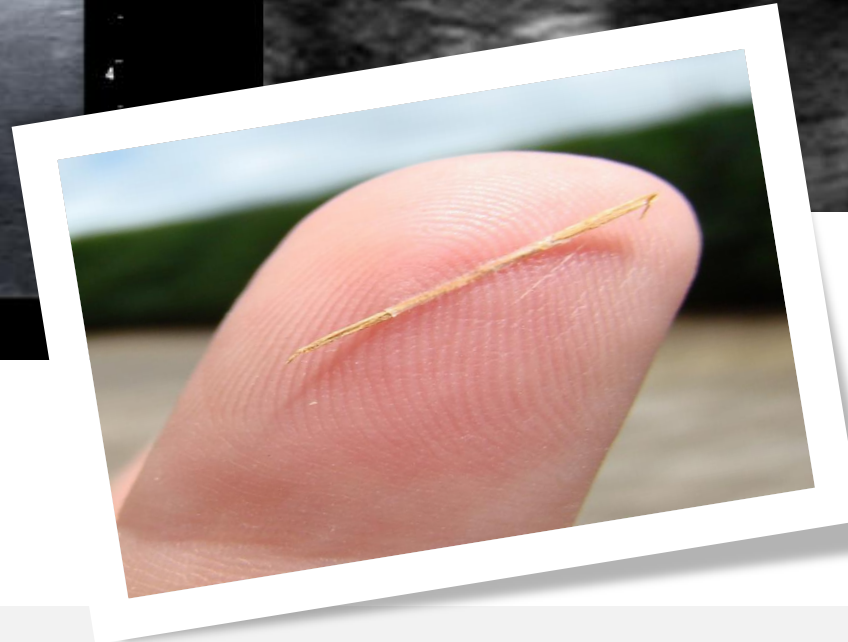

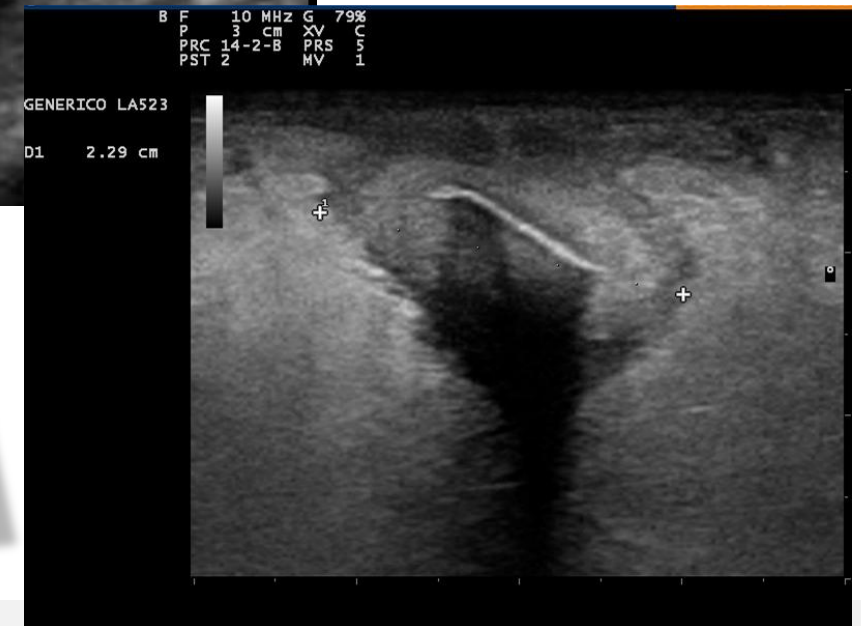

HEMATOMES



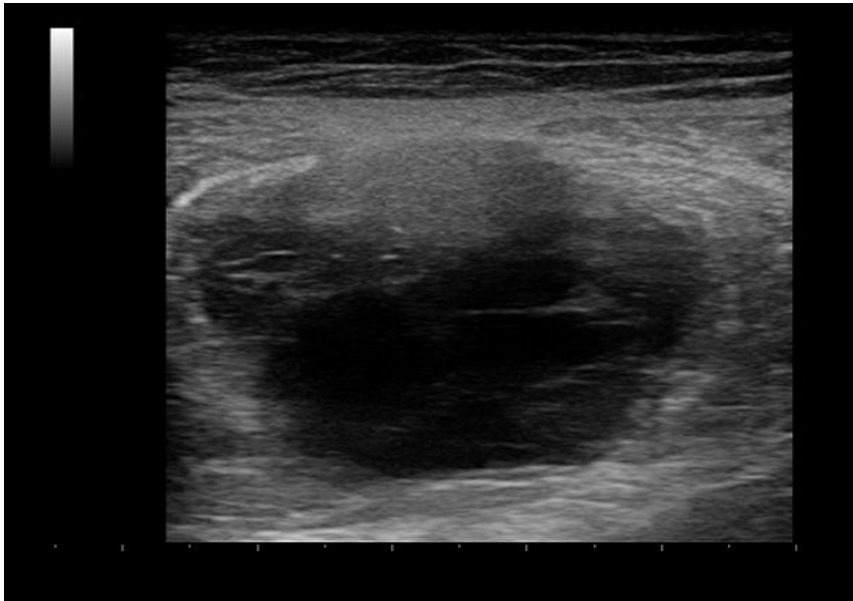

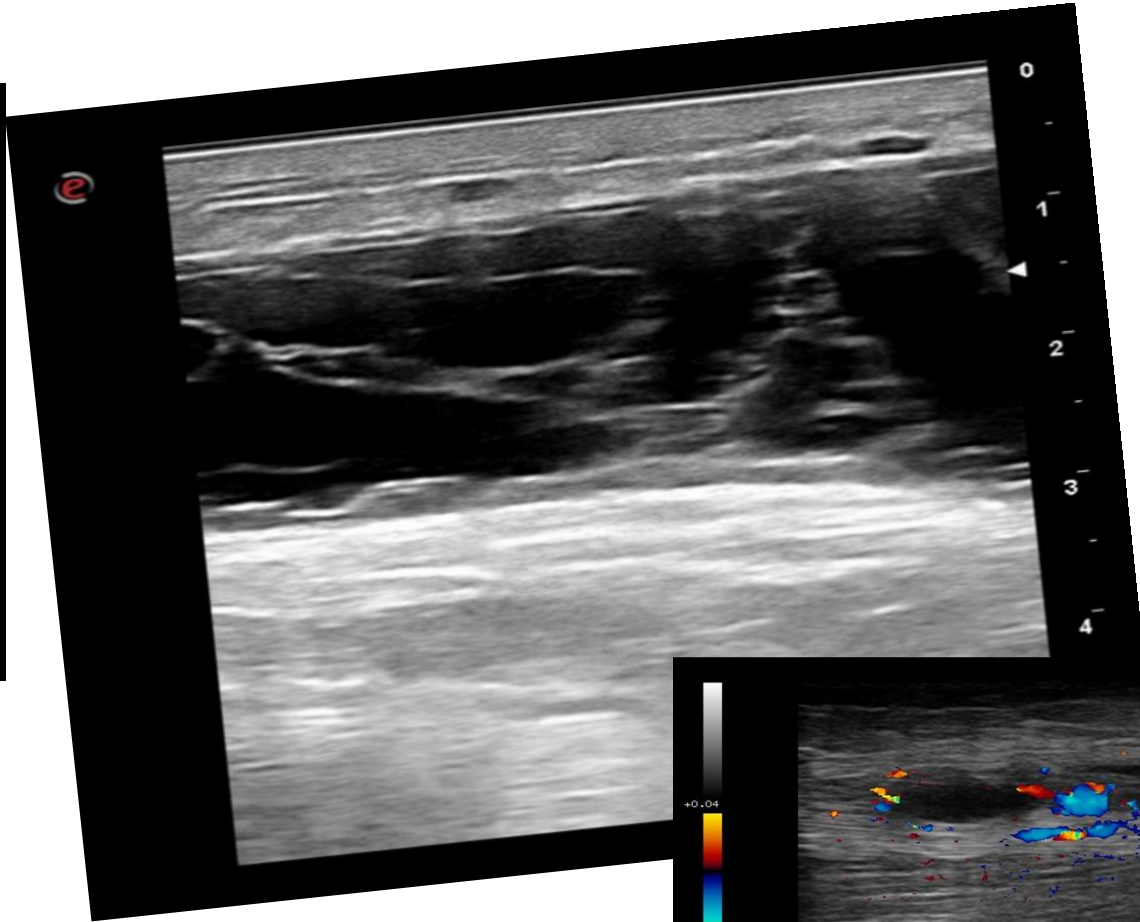

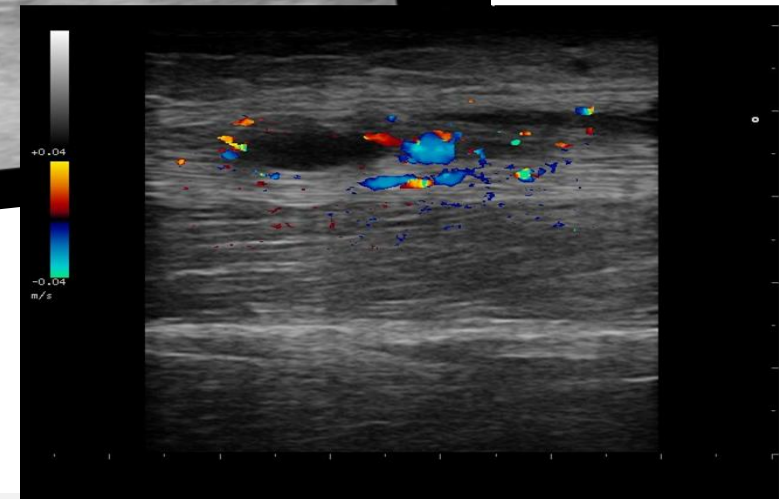

LIPOMES



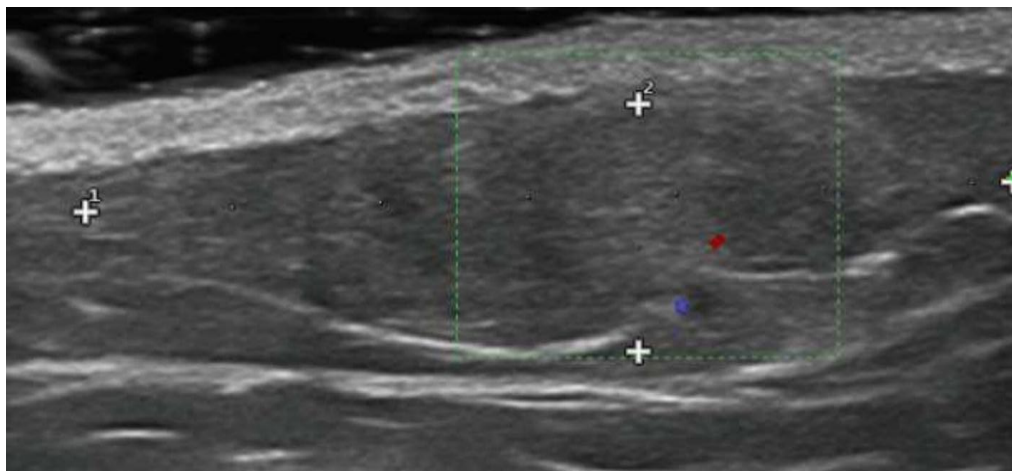

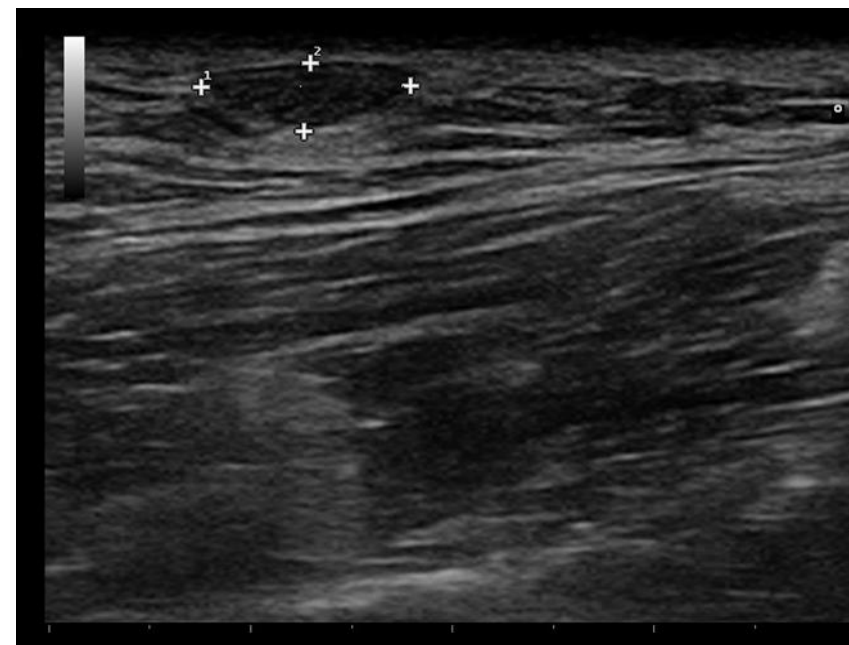

II CONGRÉS D'ECOGRÀFIA CLÍNICA EN ATENCIÓ PRIMÀRIA (ECOAP)

